ELS

NOSTRES

SENTITS

EL GUST



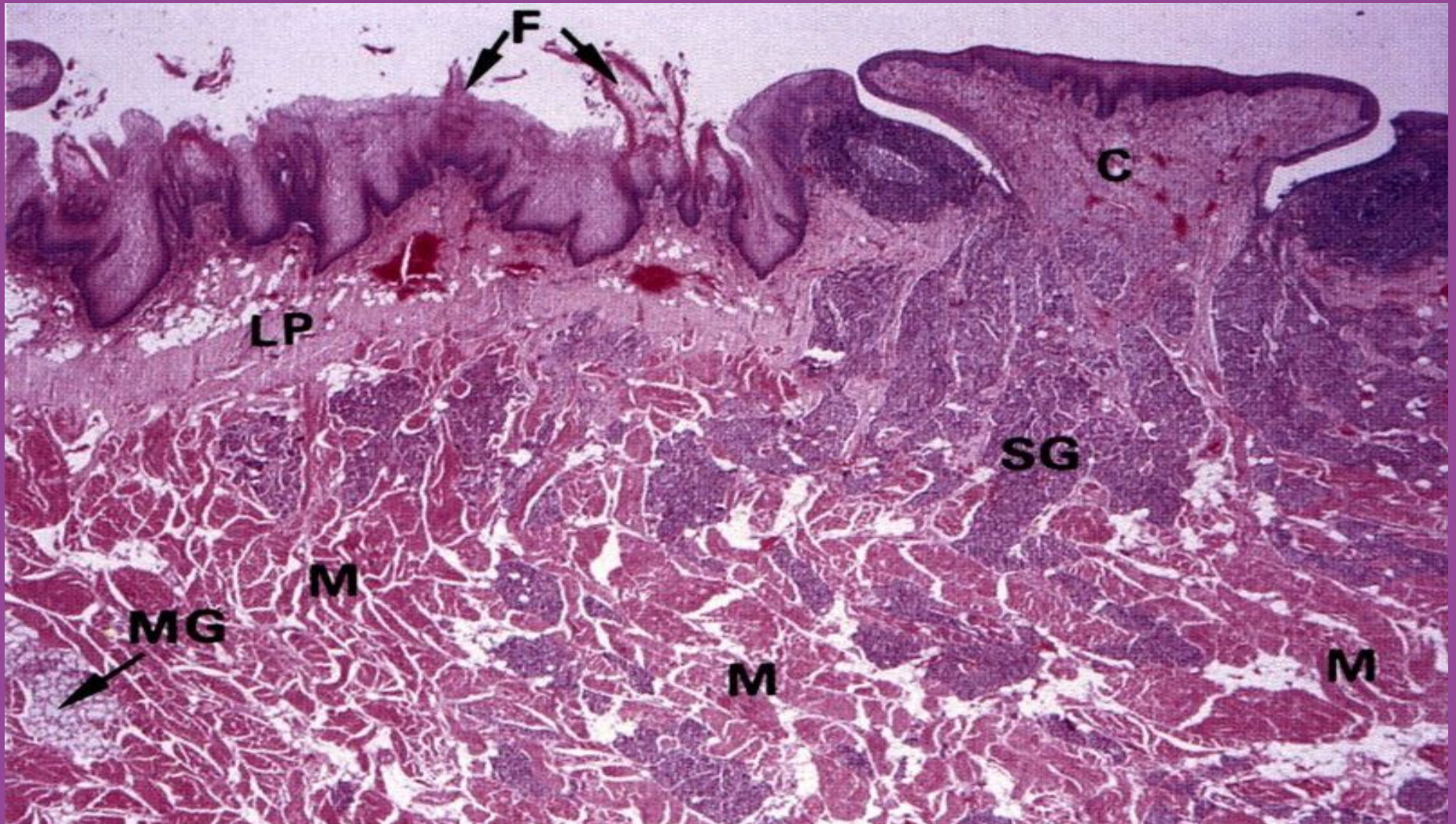

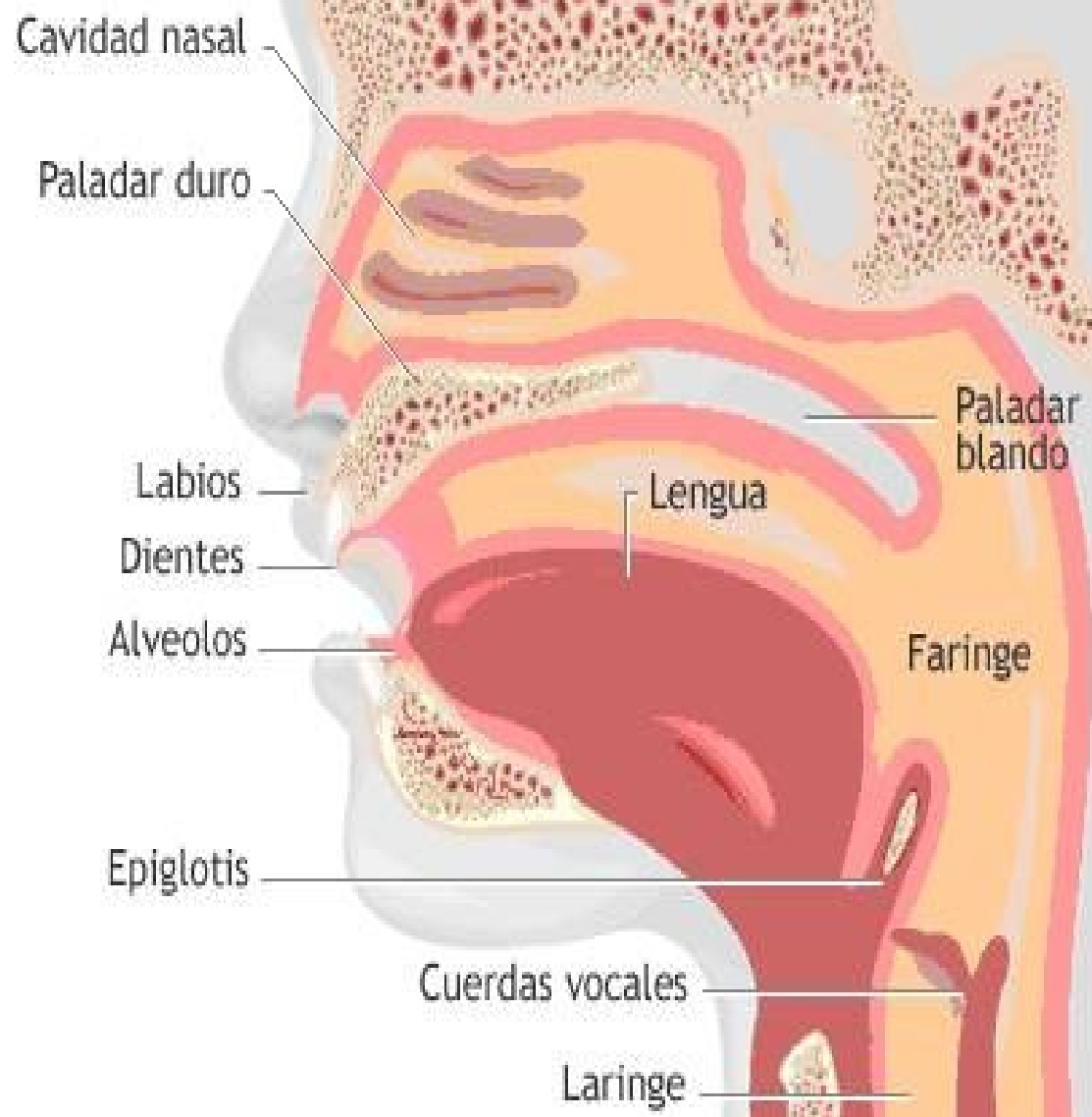

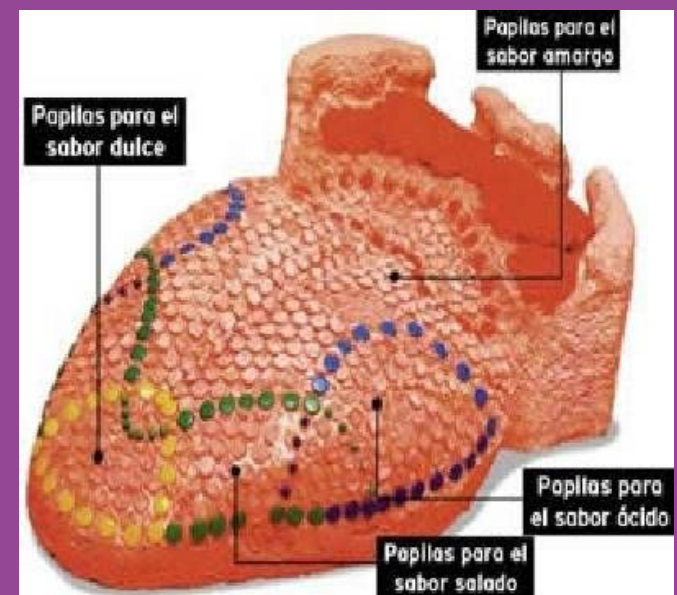

LES PAPILLES GUSTATIVES



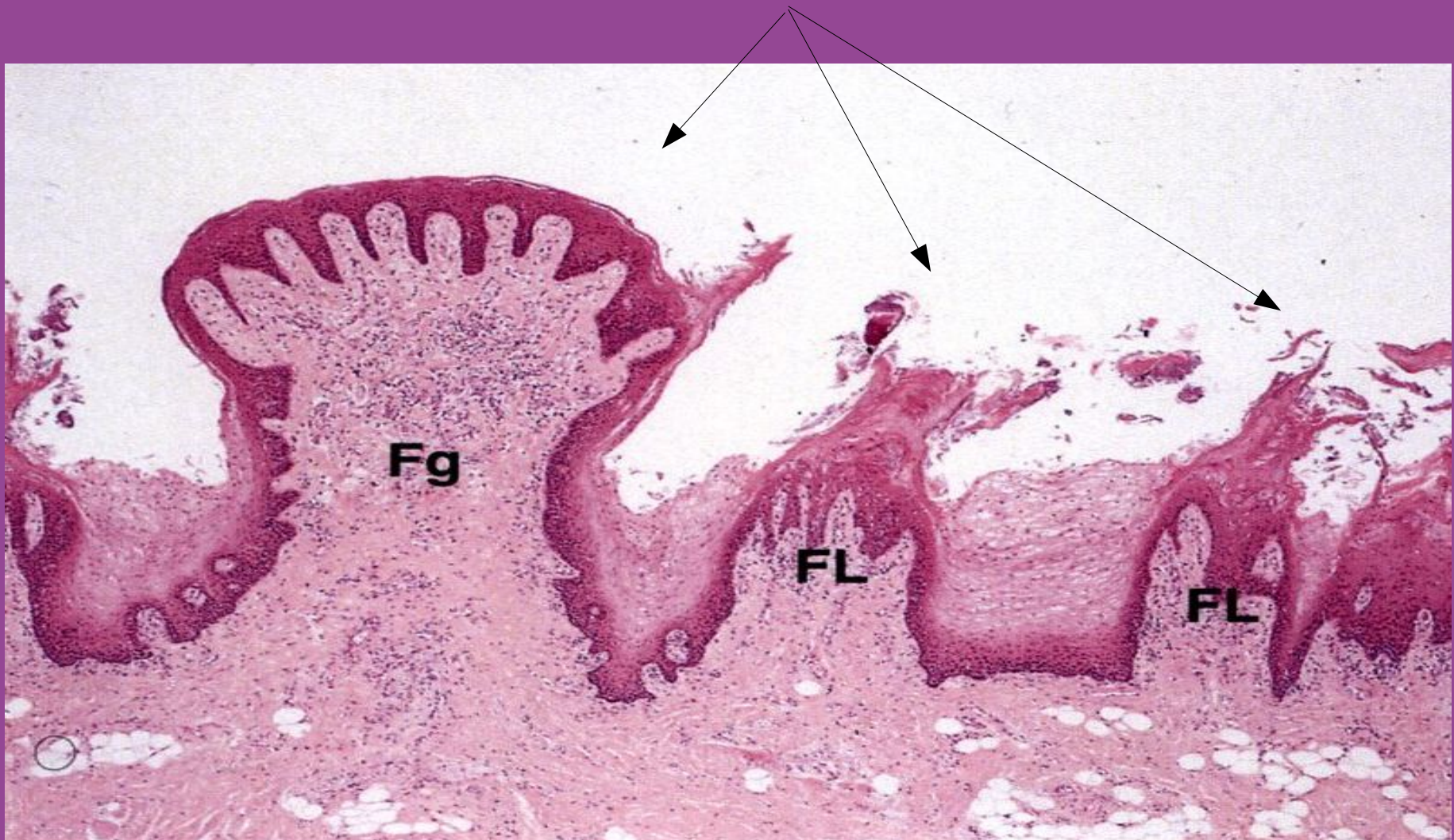

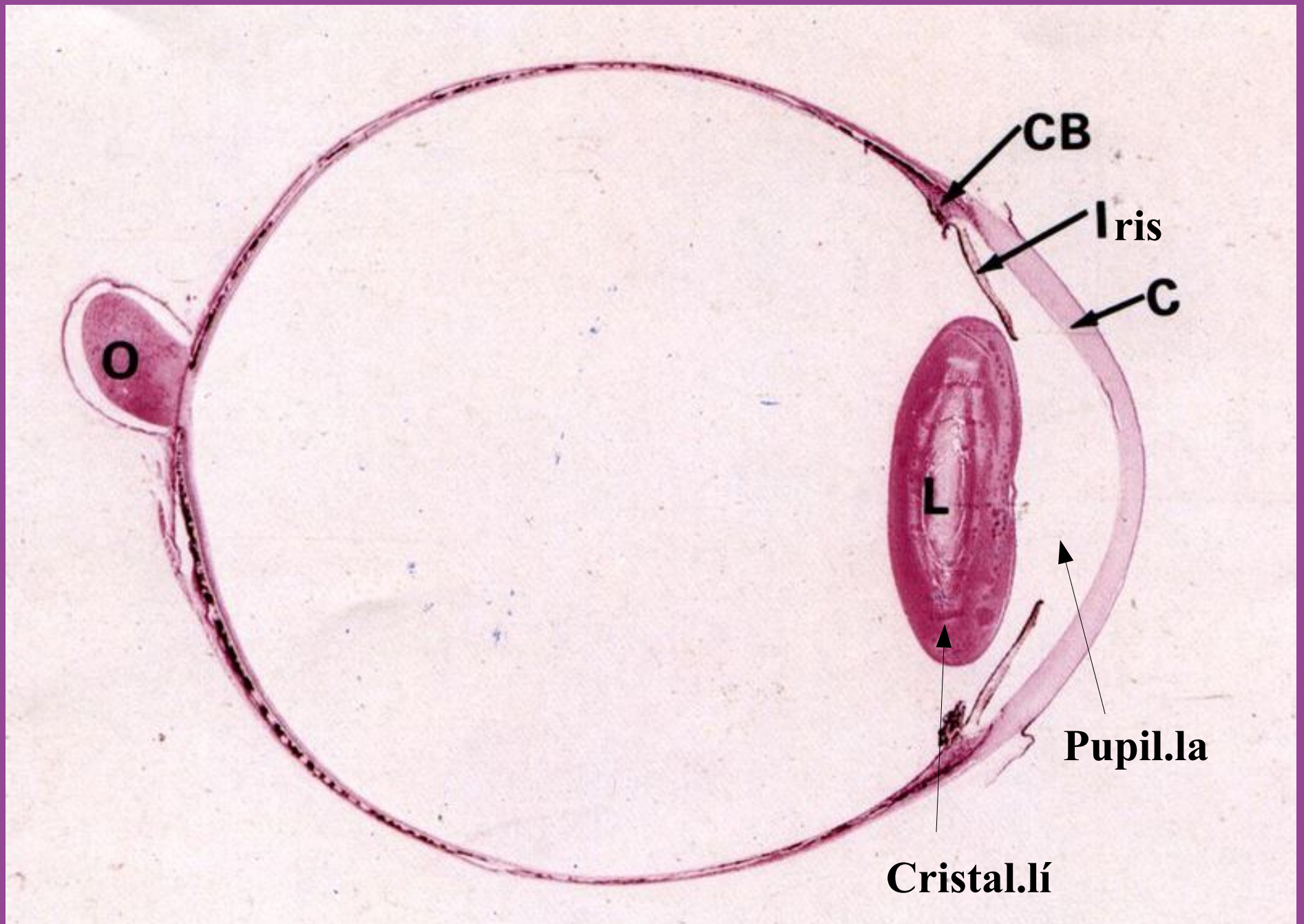

LA VISTA



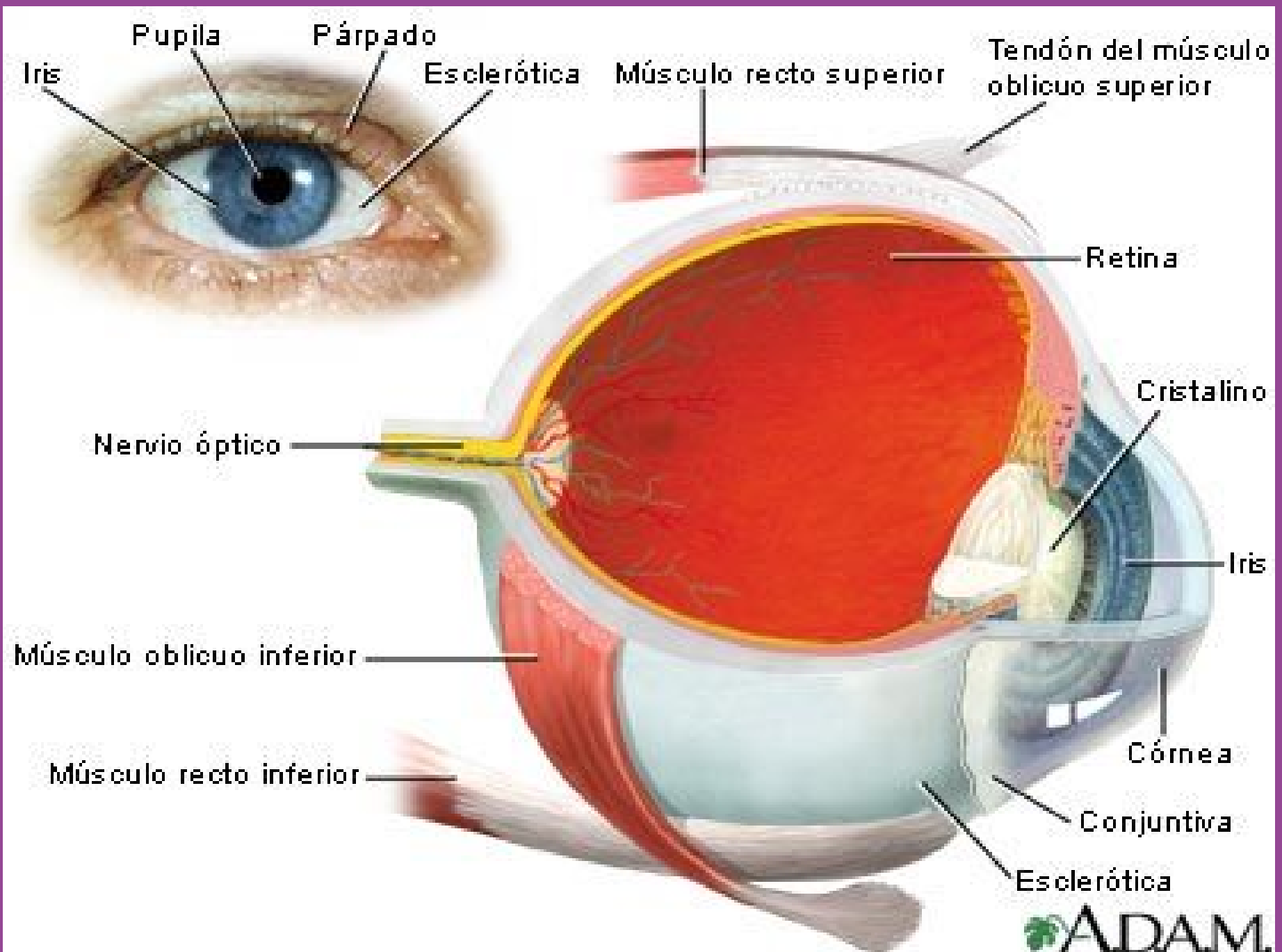

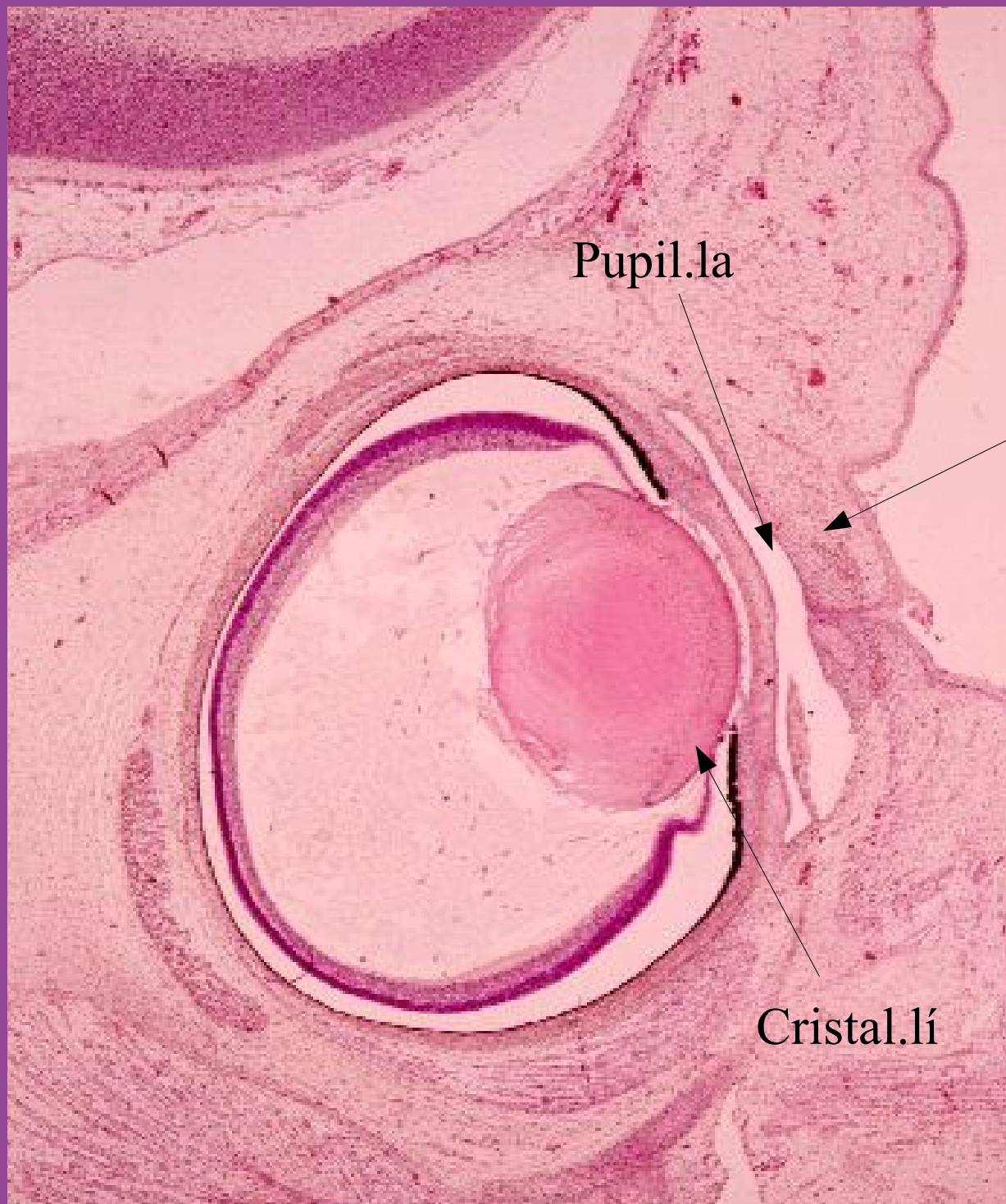

ULL FETAL



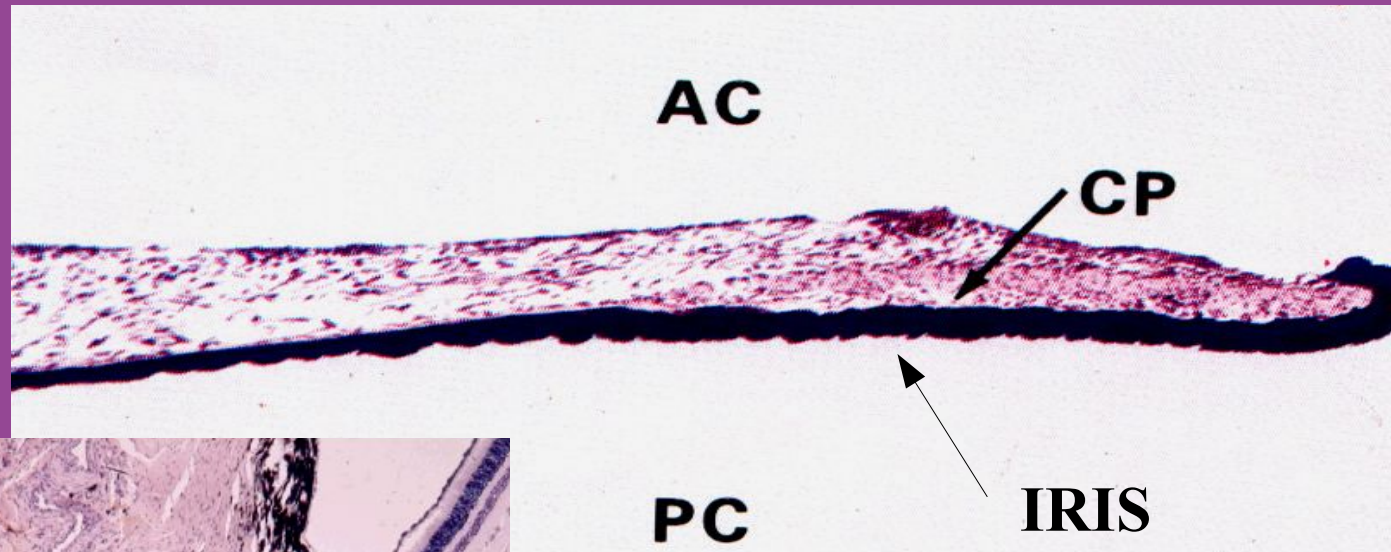

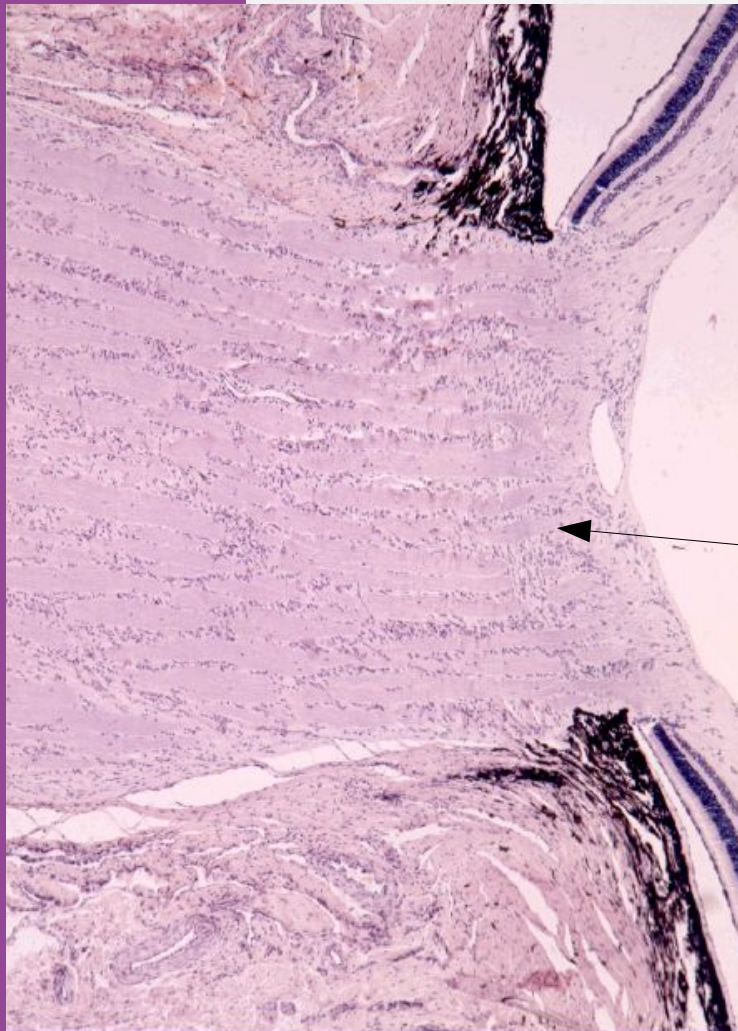

NERVI ÒPTIC

L' OÏDA





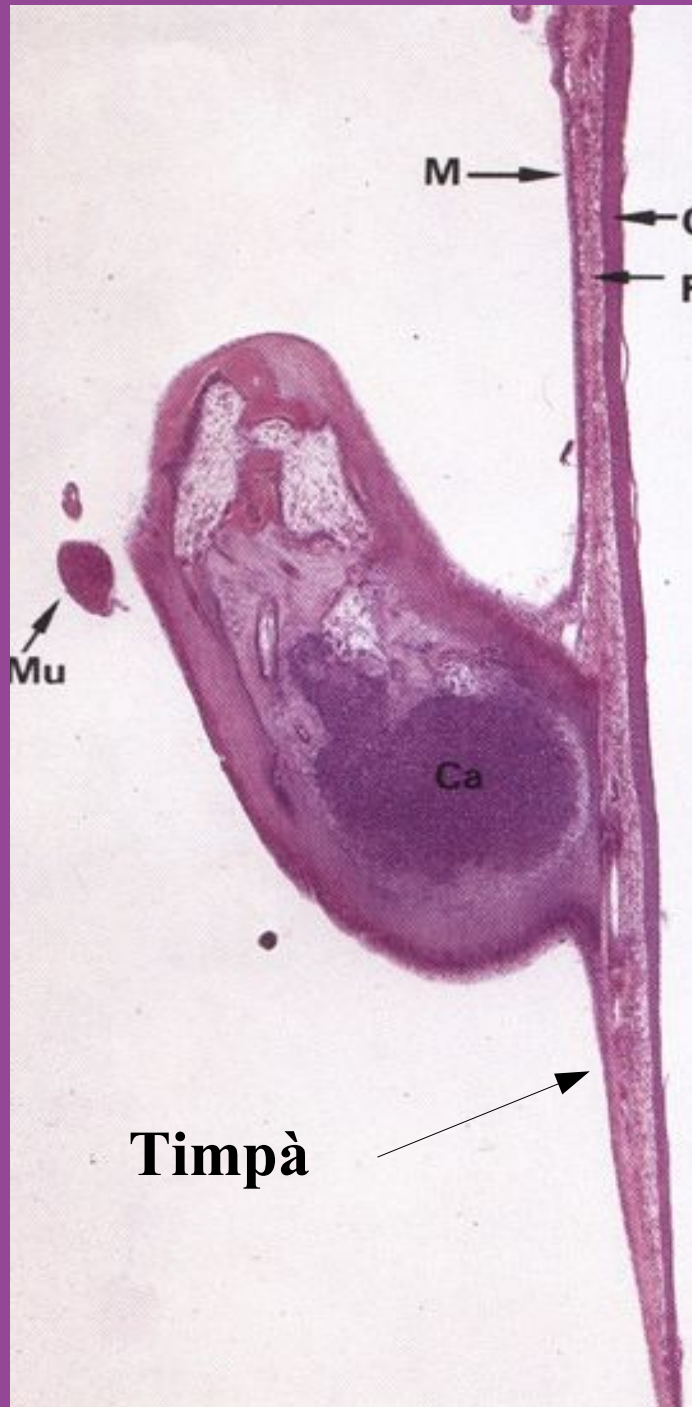

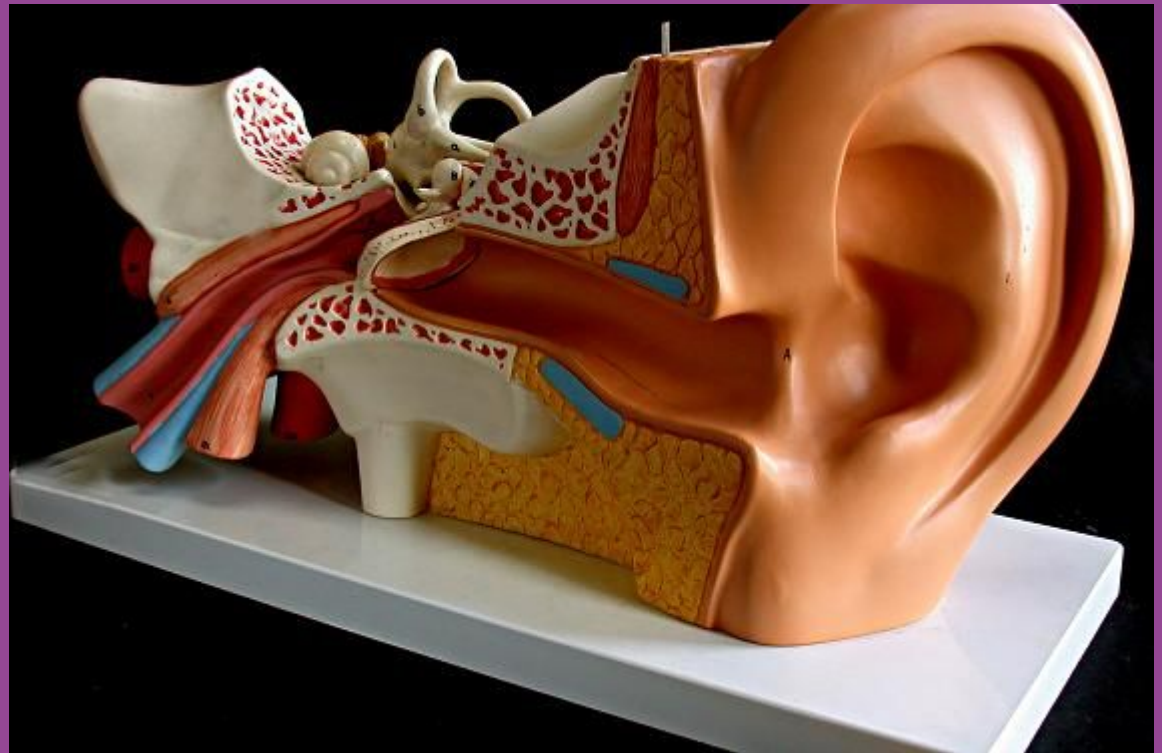

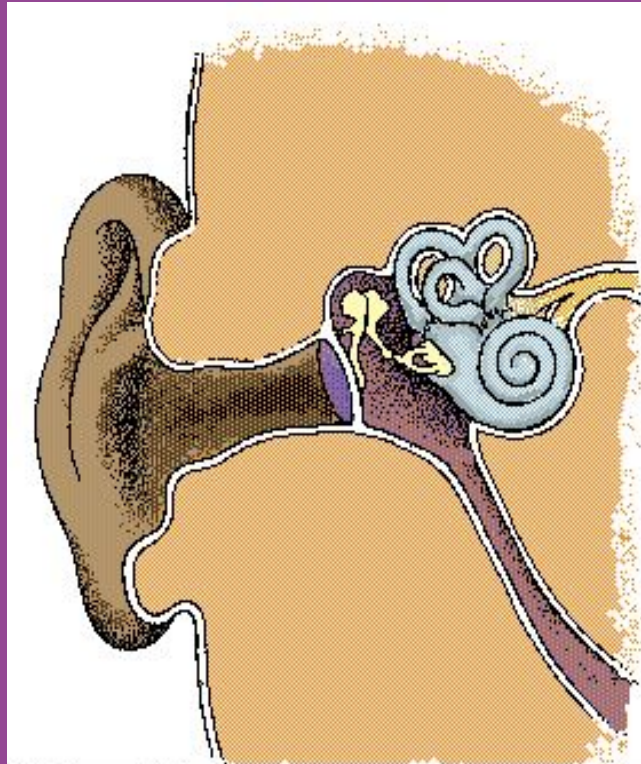

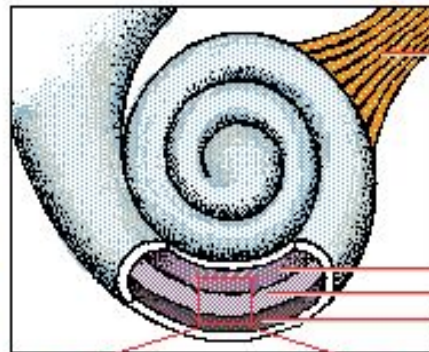

Nervio auditivo

Canal vestibular
Conducto coclear
Canal timpánico



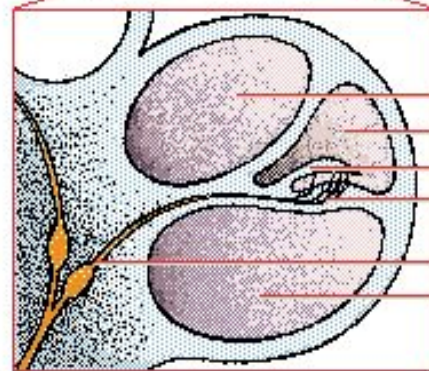

conducto
semicircular externo

conducto
semicircular
posterior

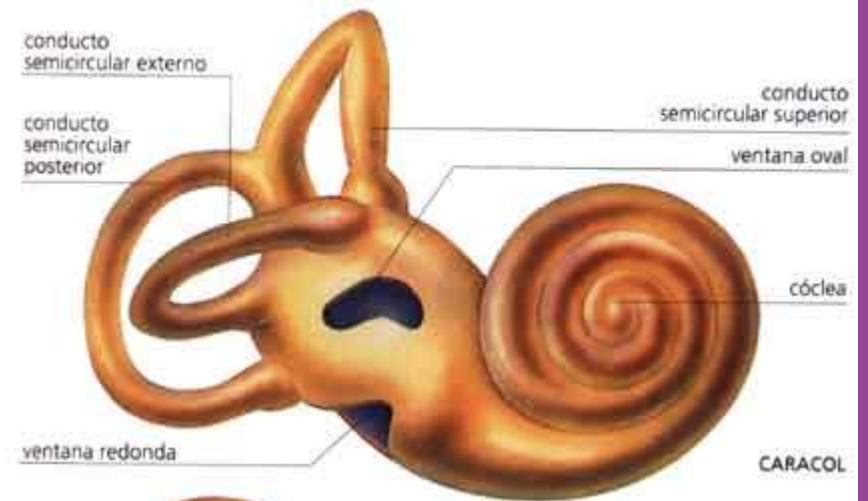

conducto
semicircular superior

ventana oval

cóclea

CARACOL



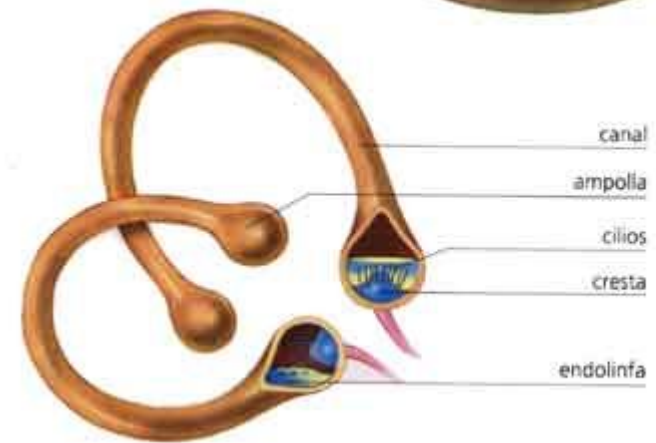

canal

ampolla

cilios

cresta

endolinfa

LA Pell

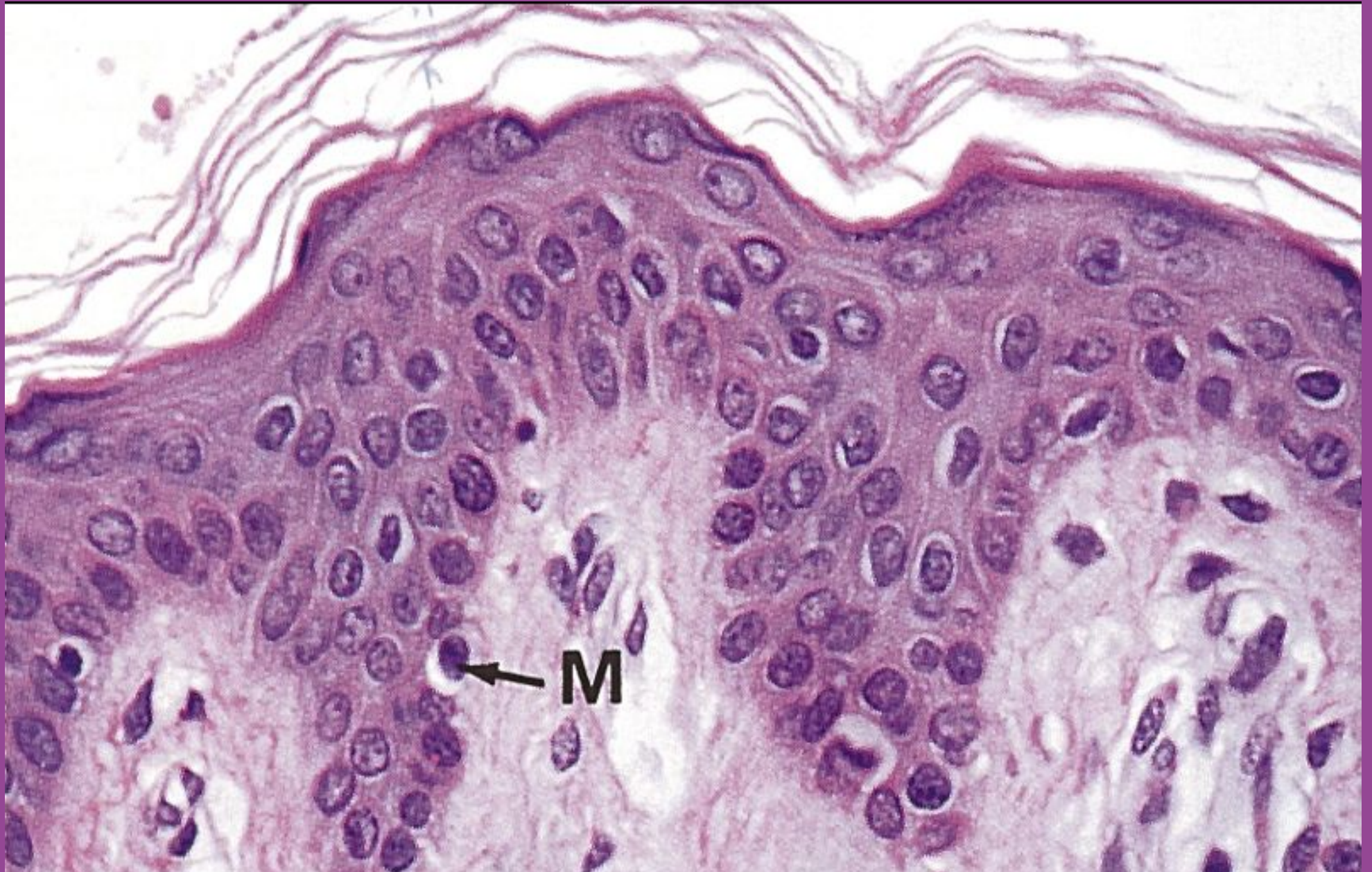

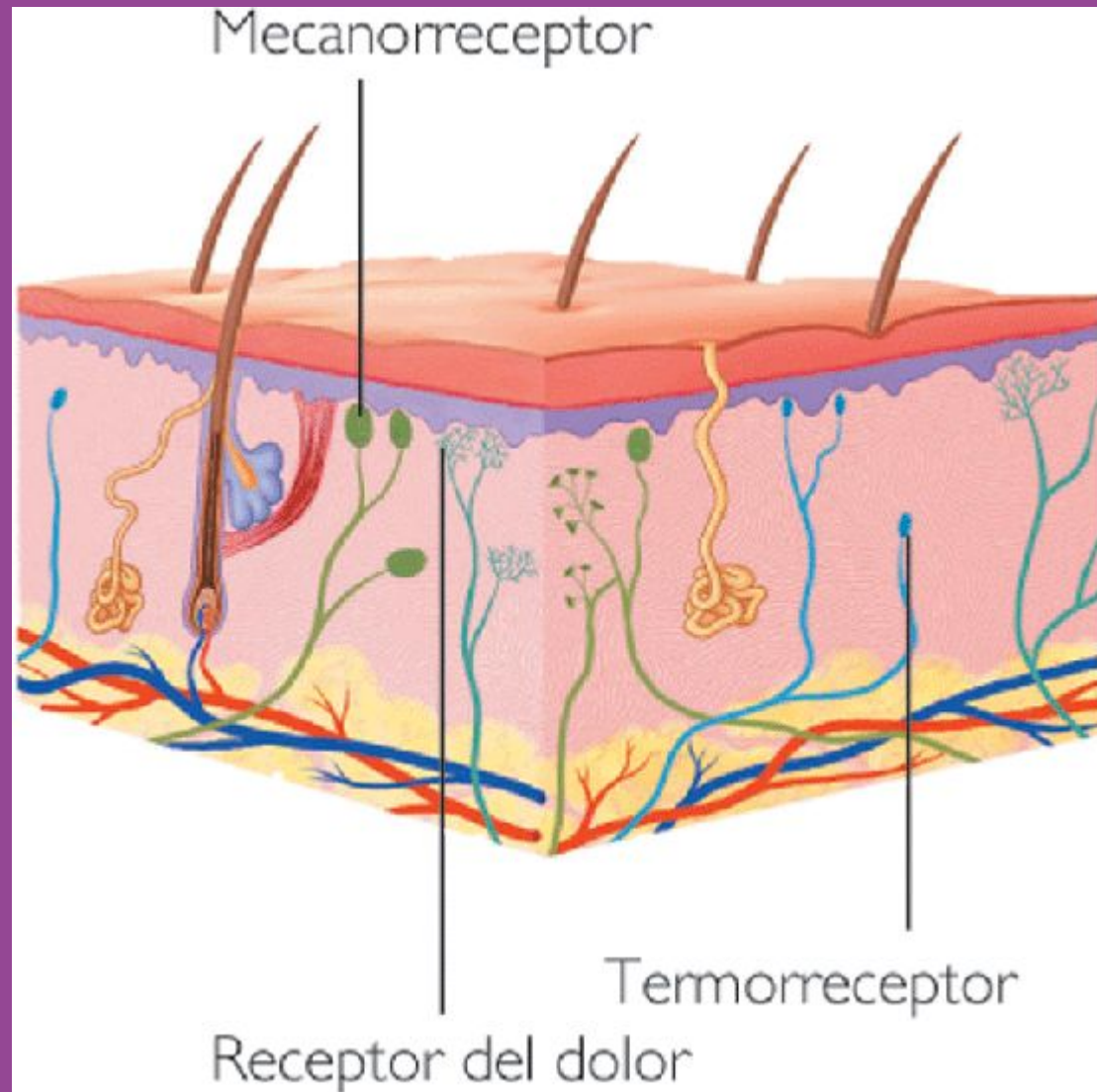

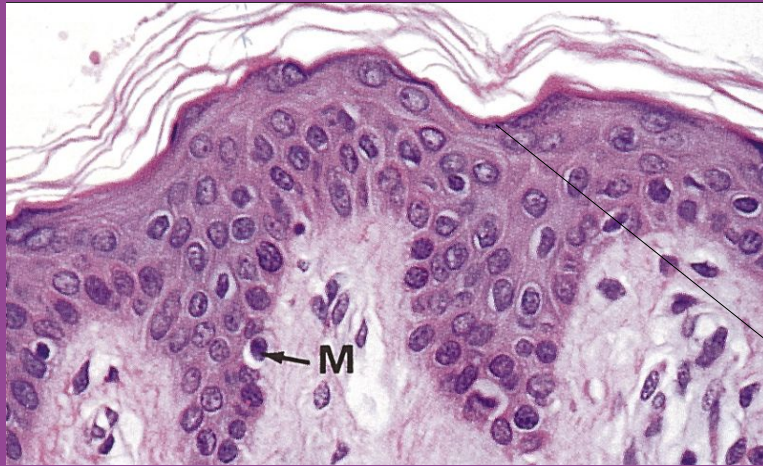

Cèl.lules epitelials





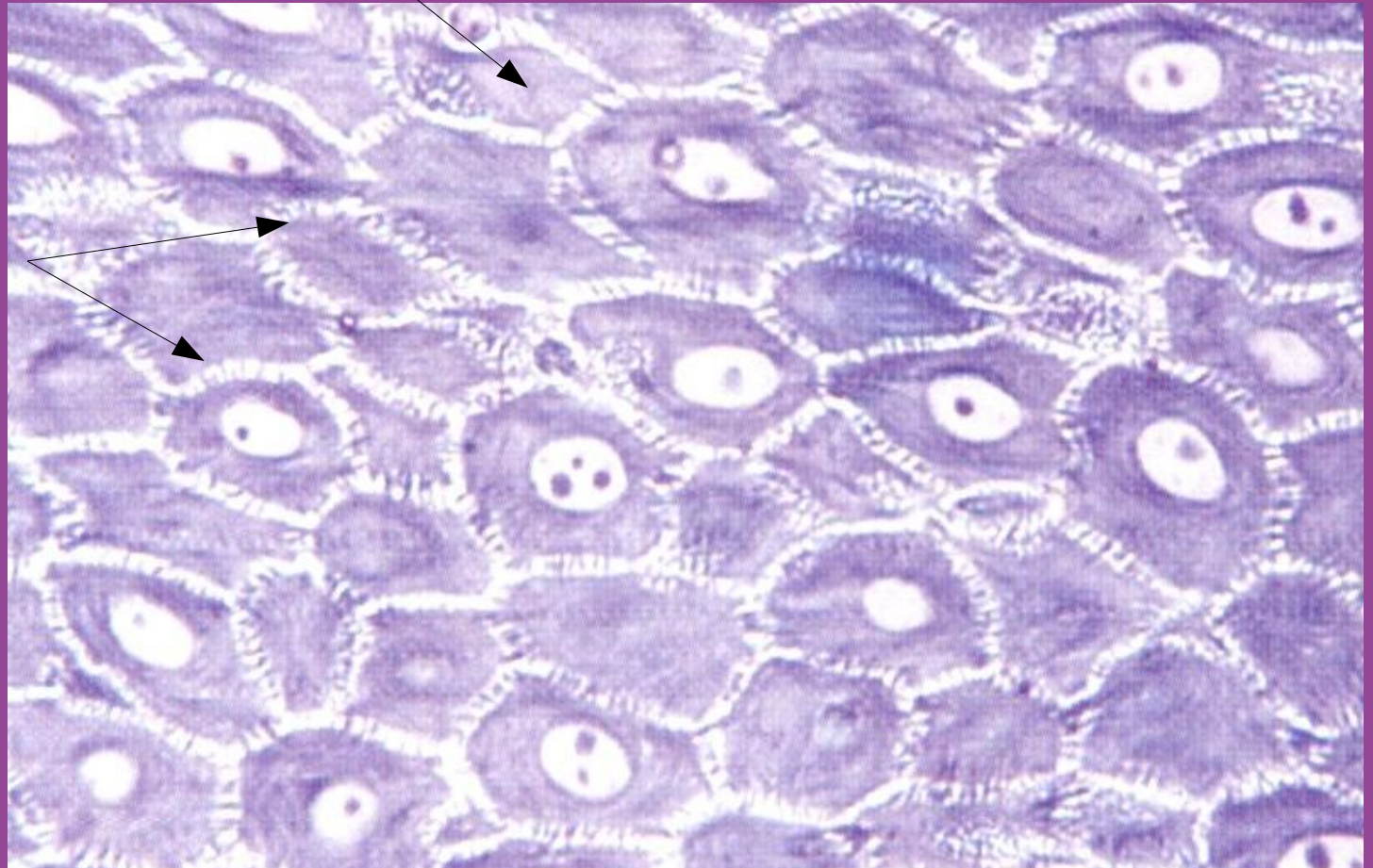

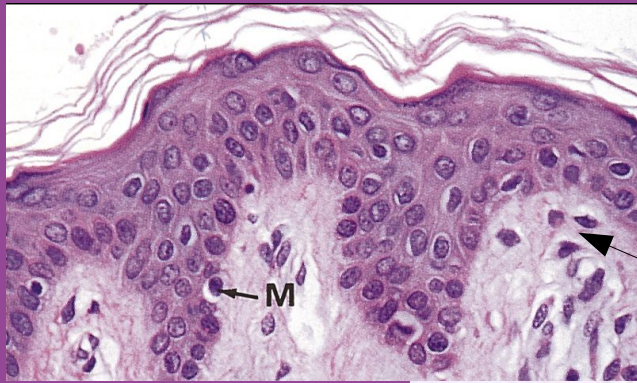

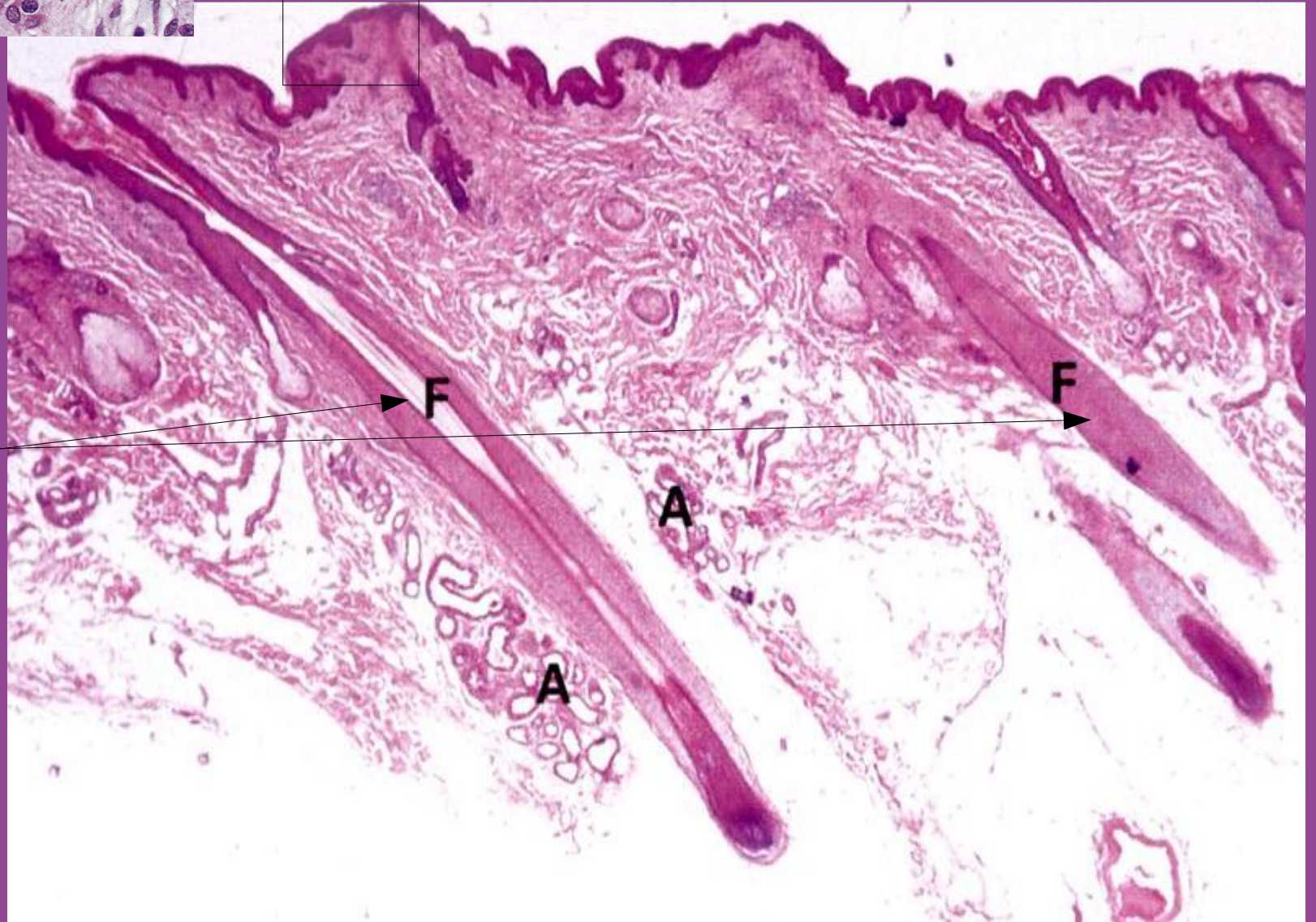

Pèl